# Can you make it pass?

Dongcheul Han, M.D.

Pusan National University Yangsan Hospital

### M/59 Stable AP

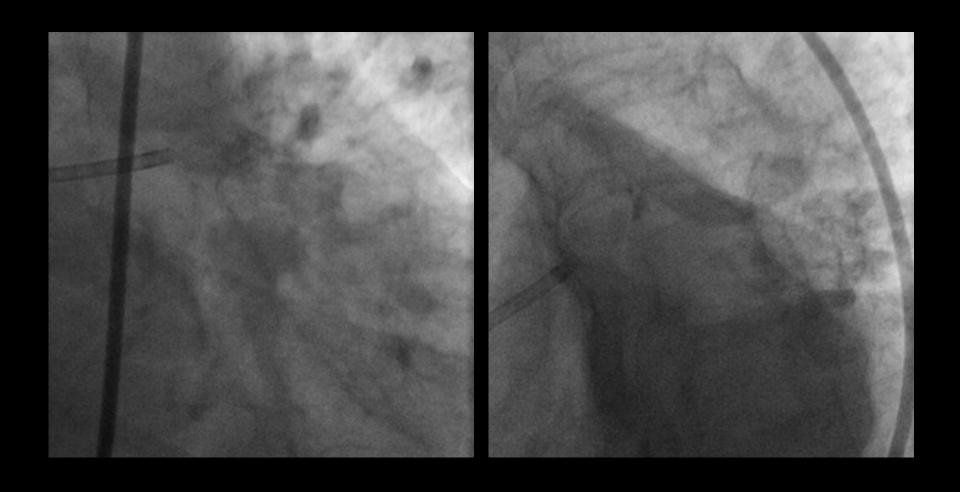

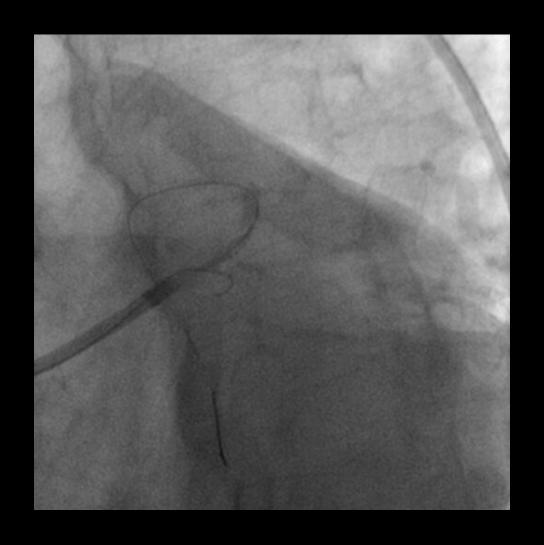

Can you make it pass through the lesion?

### M/70 Stable AP

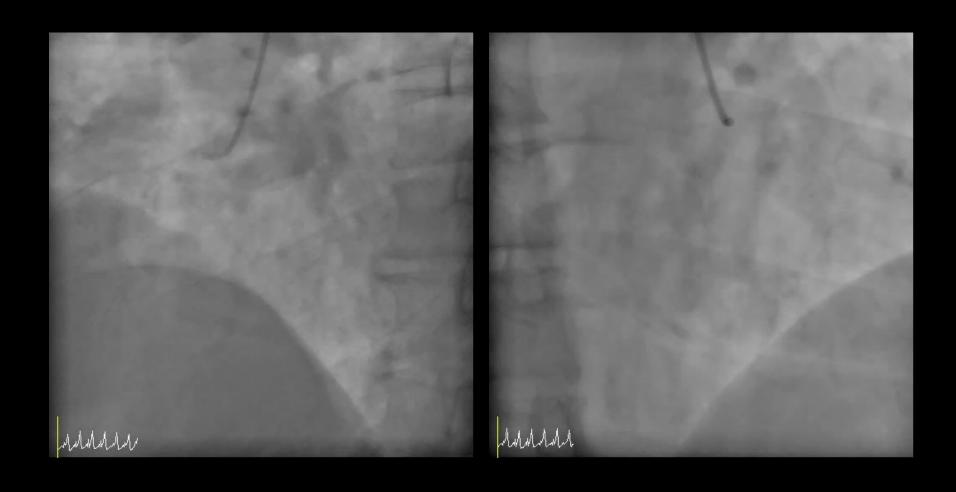

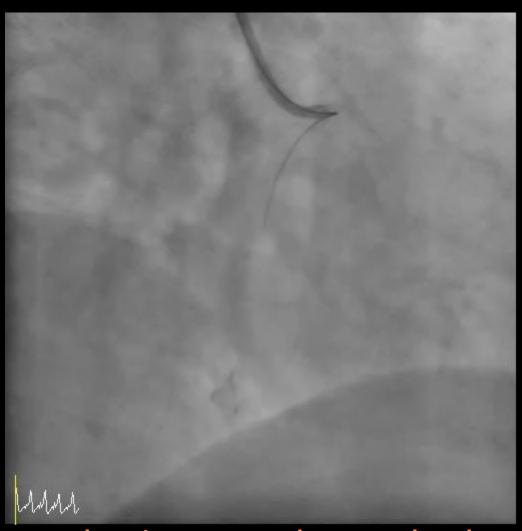

Can you make it pass through the lesion?

### M/63 Unstable AP

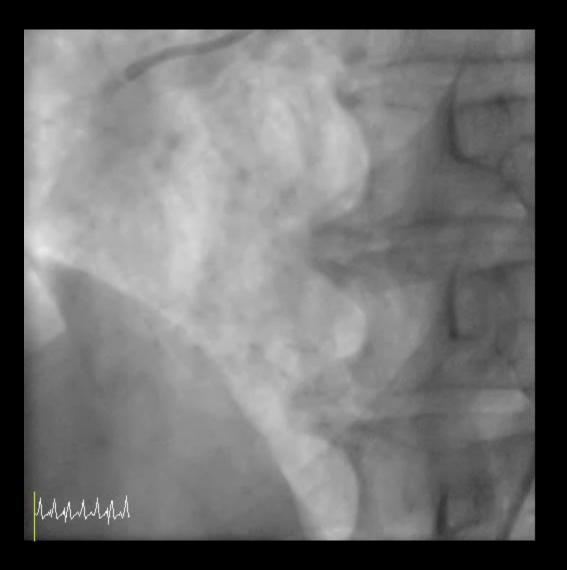

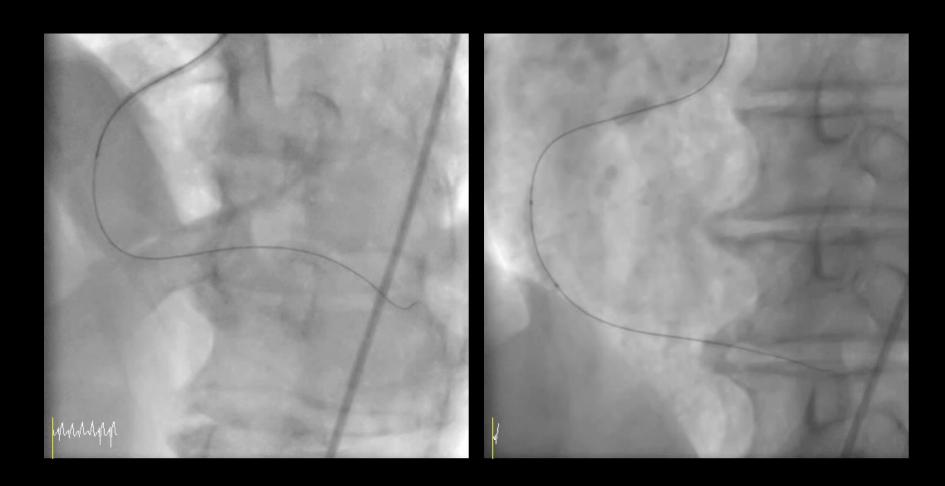

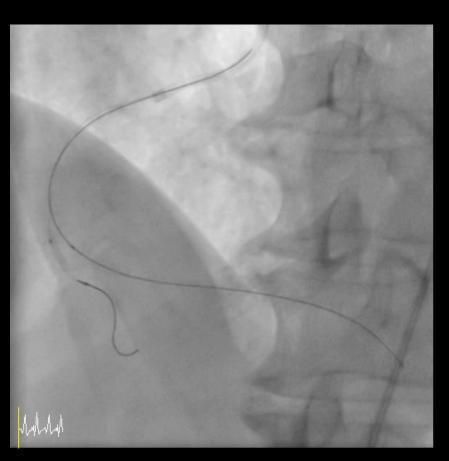

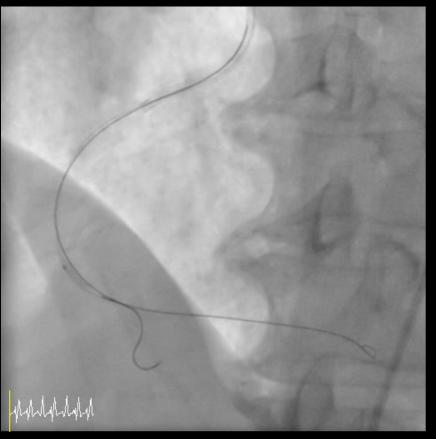

Can you make it pass through the lesion?

#### Specially designed microcatheters

- We have performed successful PCI with
  - Venture<sup>TM</sup> microcatheter
  - Crusade<sup>TM</sup> microcatheter
  - Tornus<sup>TM</sup> microcatheter

### In 1st case

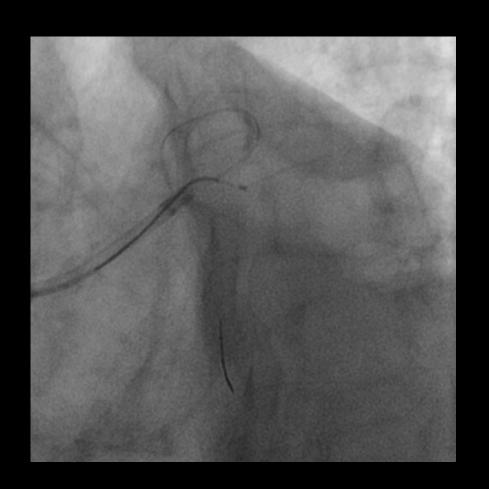



→ Venture microcatheter

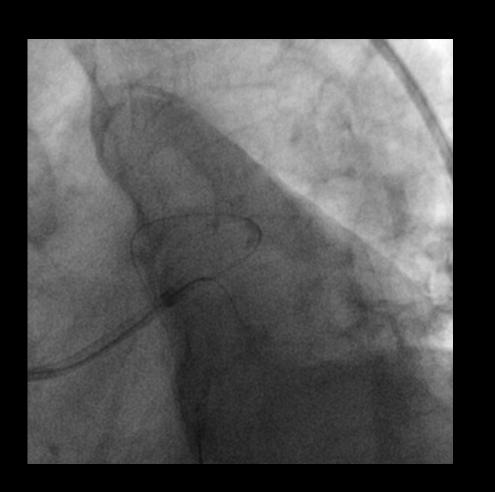

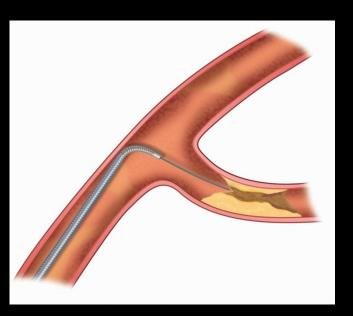

## In 2<sup>nd</sup> case

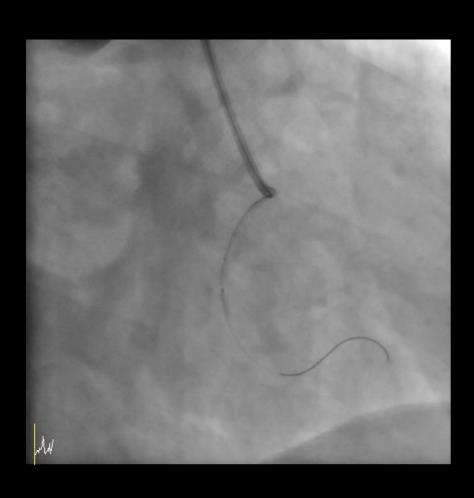

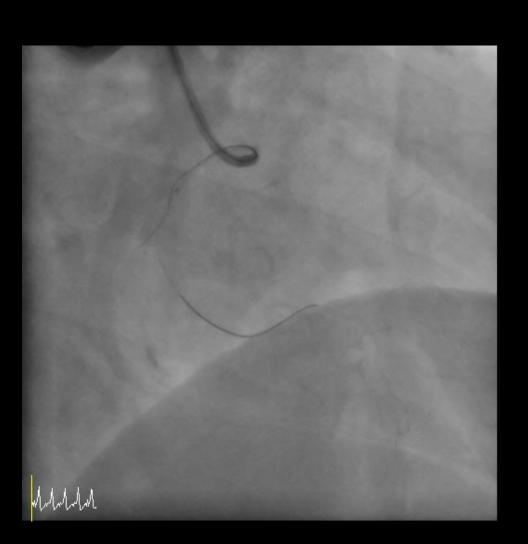

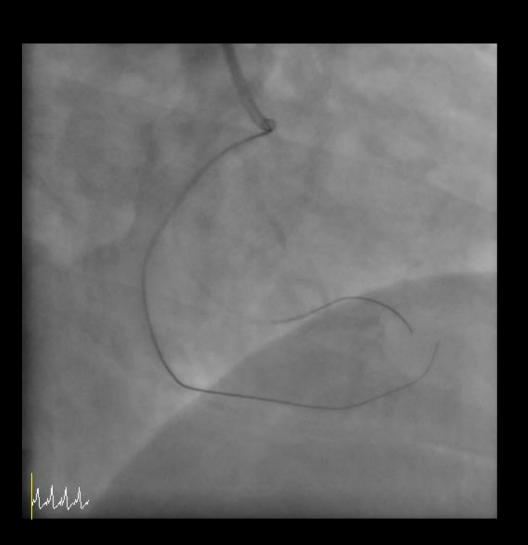

### In 3<sup>rd</sup> Case



