# Too Low FFR - IVUS, HELP!

Gillian Balbir Singh, MBChB, MPH / Eun-Seok Shin, MD, PhD

Division of Cardiology
Ulsan University Hospital
University of Ulsan College of Medicine



#### **Presenter Disclosure Information**

Presenter: Gillian Balbir Singh

Title: Too Low FFR – IVUS, HELP!

No relationships to disclose No industry sponsorship



#### Case 1: M / 71

- C.C: Resting chest pain for 1 month
- Risk factors: hypertension, dyslipidemia
- Lipids:

Total cholesterol mg/dl	149
HDL	39
TG	145
LDL	95

- ECG: WNL
- EchoCG: WNL, EF= 65%



### **TMT:** Negative

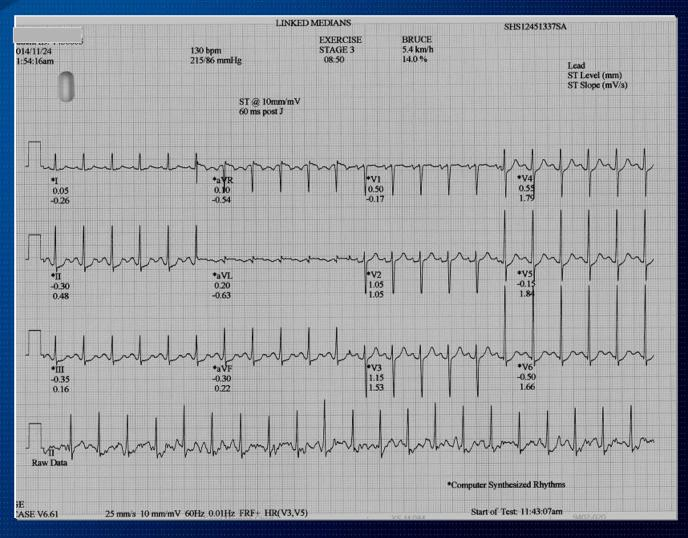



# CAG

Right



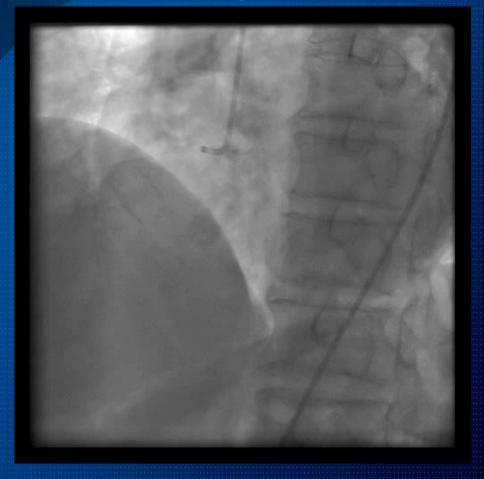

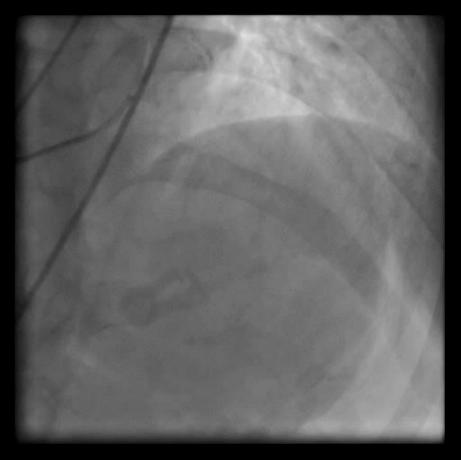



#### FFR

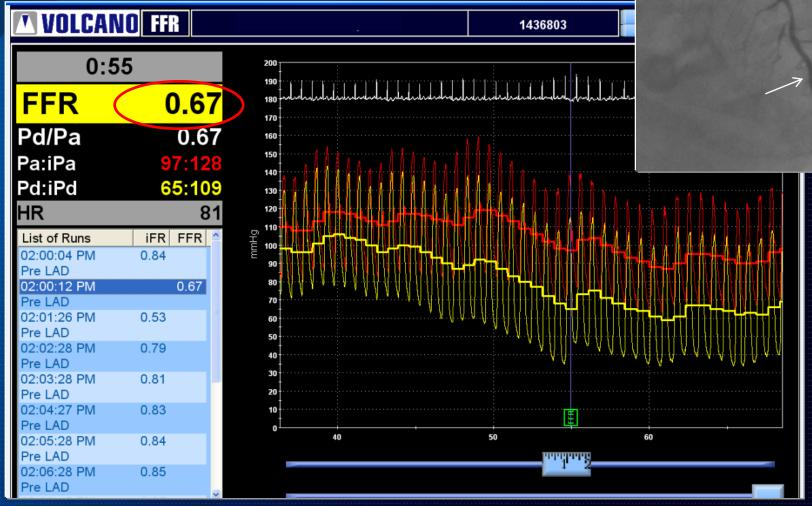



3 tandem lesions

Where is the target lesion?



#### FFR

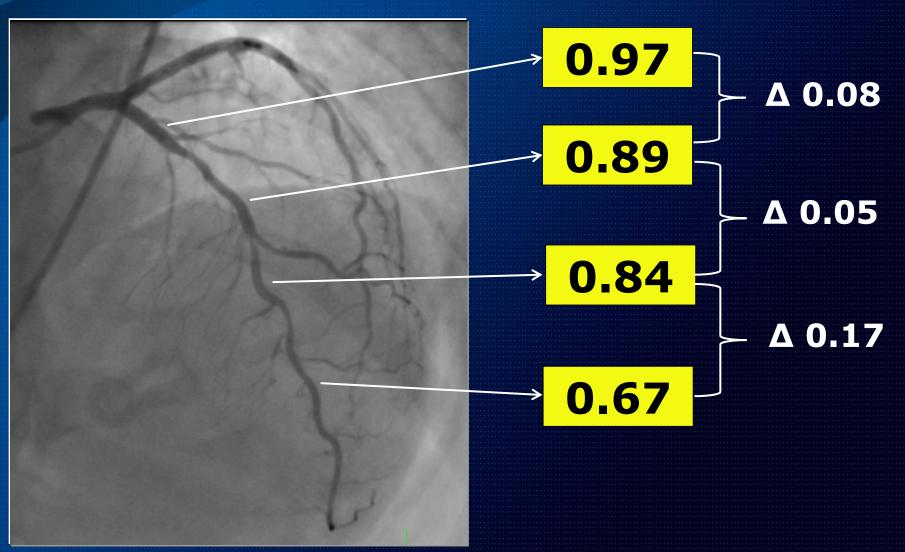



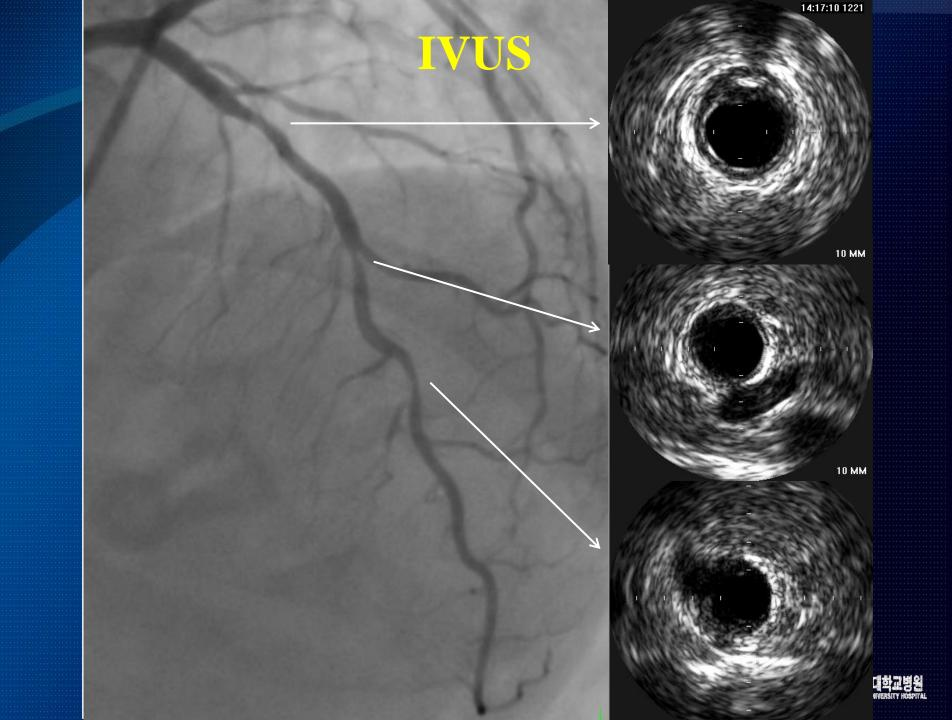

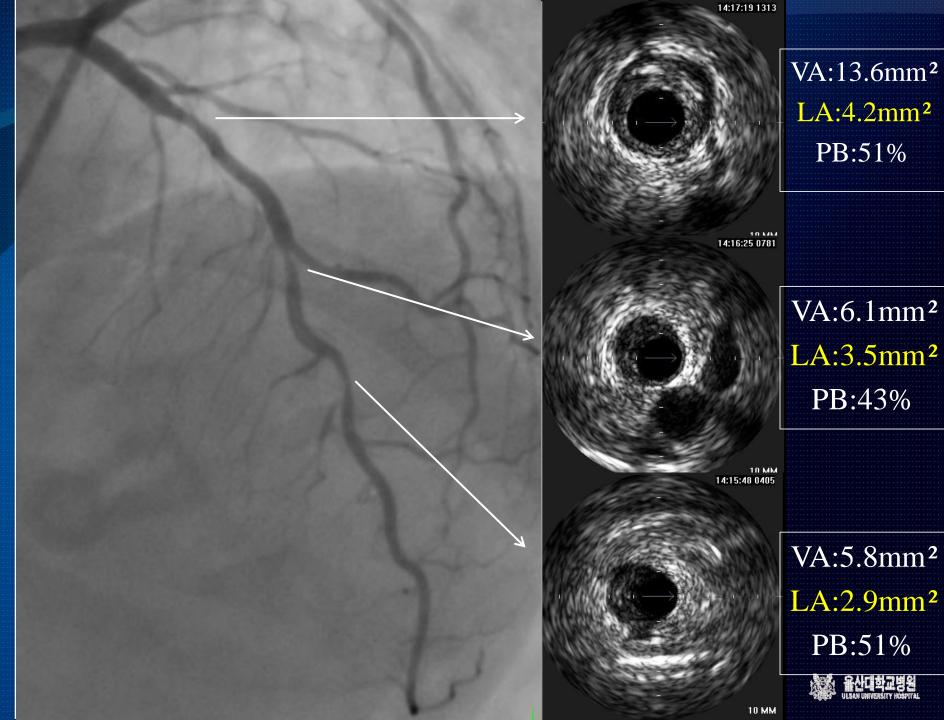

LA:4.2mm<sup>2</sup> PB:51%

LA:2.9mm<sup>2</sup>

PB:51%



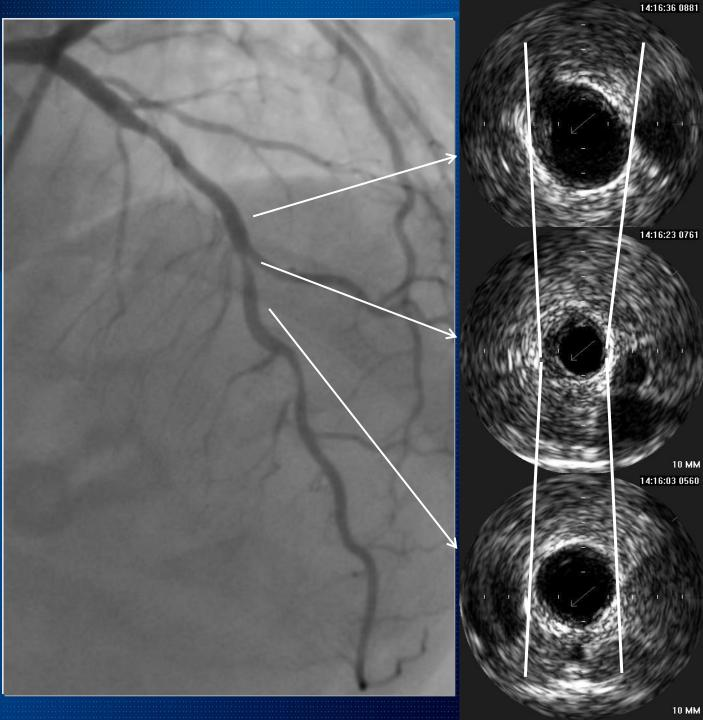

# Negative remodeling

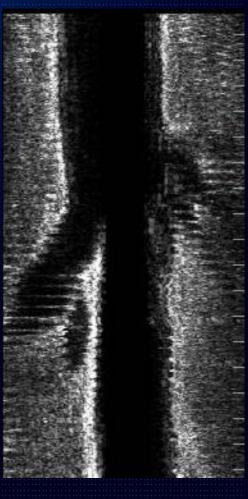



# Stenting at dLAD

Balloon

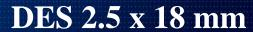

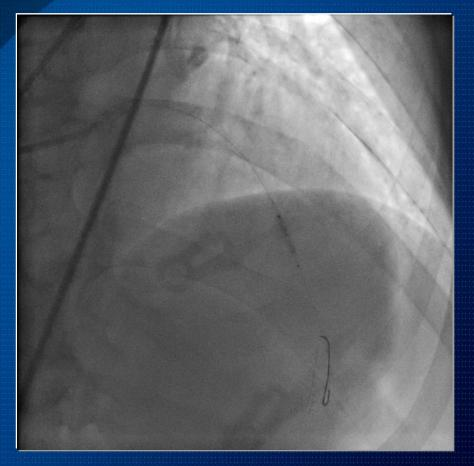

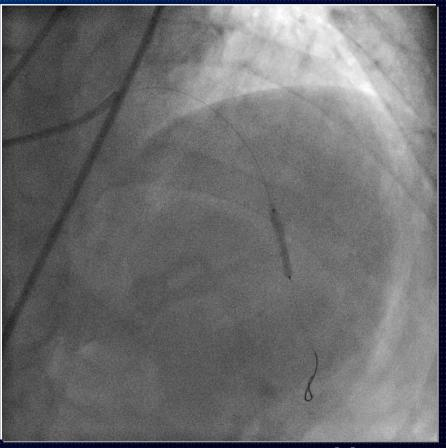



# After stenting at dLAD

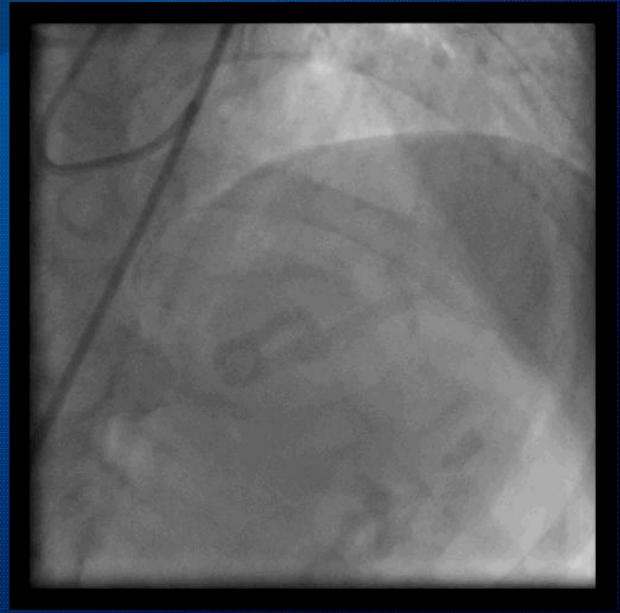



#### **Final FFR**

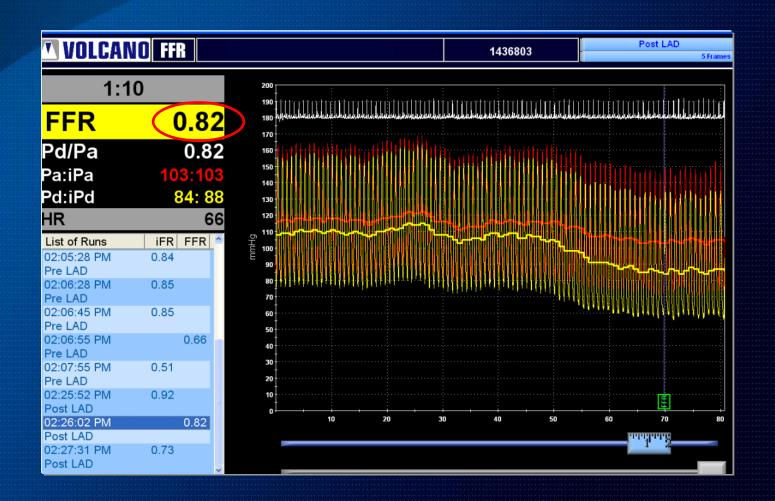



#### Case 2: M / 78

- C.C: chest pain on exertion 1 week ago
- Risk factors: hypertension, dyslipidemia
- Lipids:

Total cholesterol mg/dl	141
HDL	48
TG	96
LDL	83

- ECG: Non-specific ST change
- EchoCG: EF=63%
- TMT: positive



# CAG

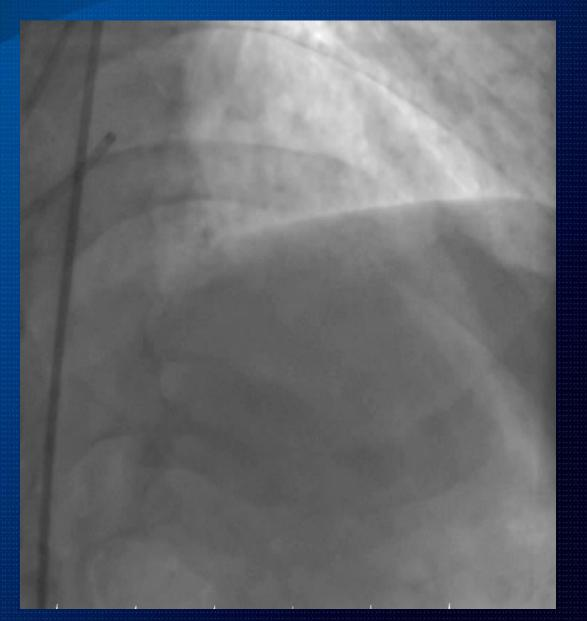



# Stenting at LAD

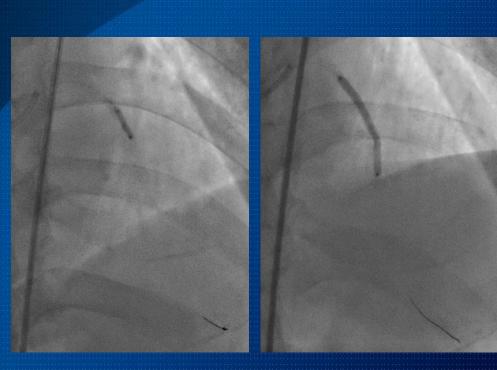

Balloon

Stenting
DES 3.0 x 38 mm

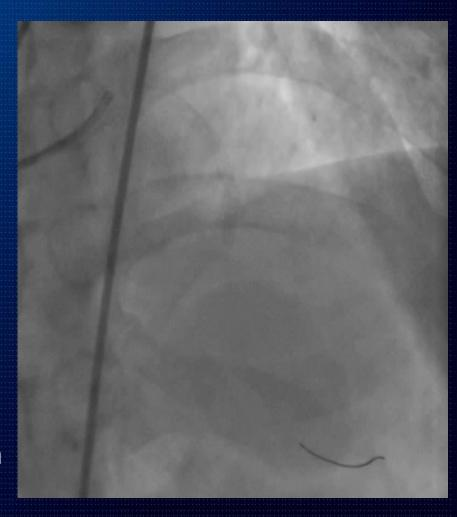



### FFR in LAD

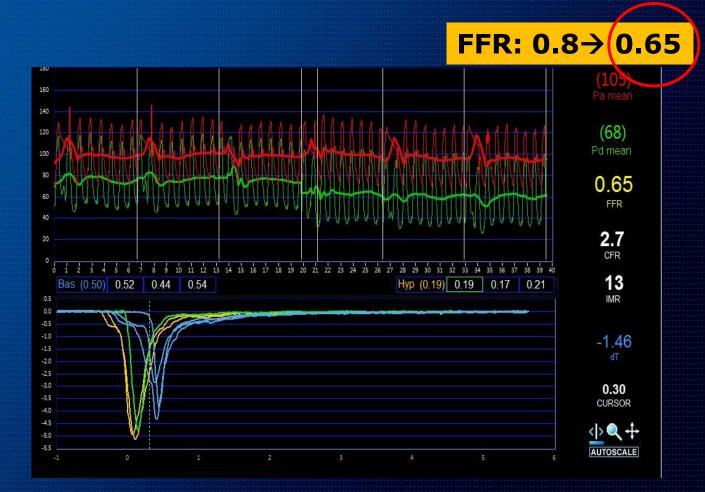



# Angiography Review

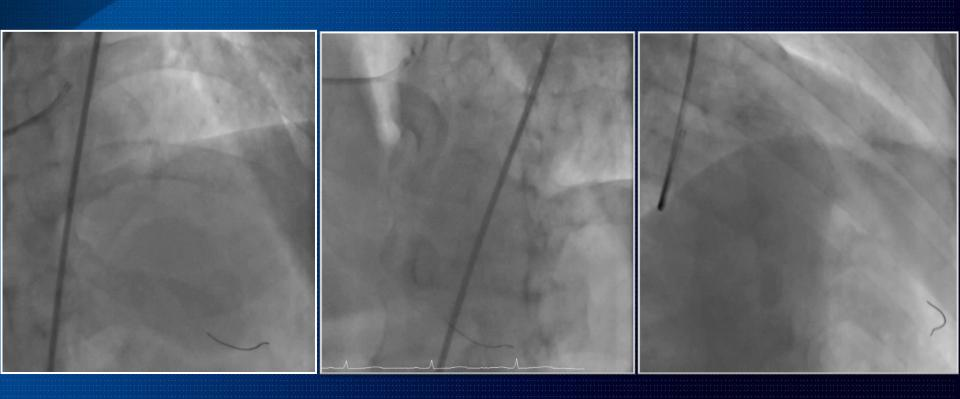



### What happened?

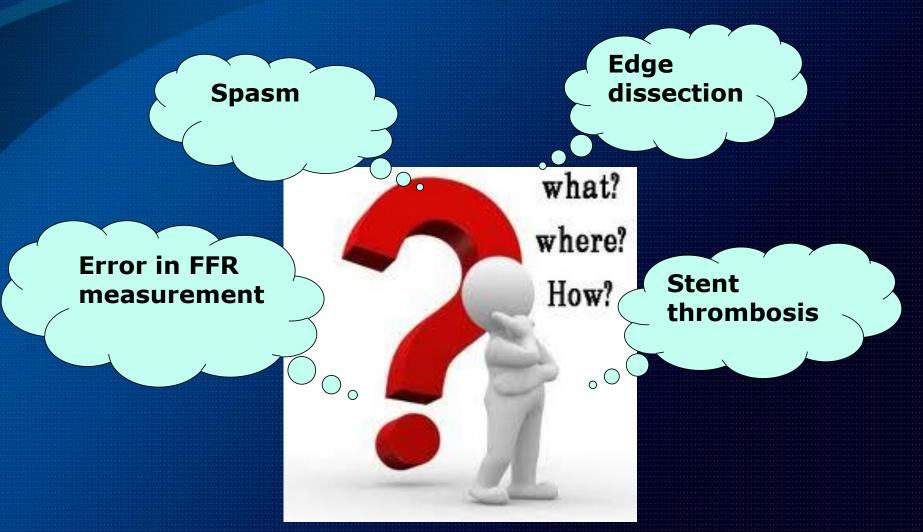



### **Post-stent IVUS**

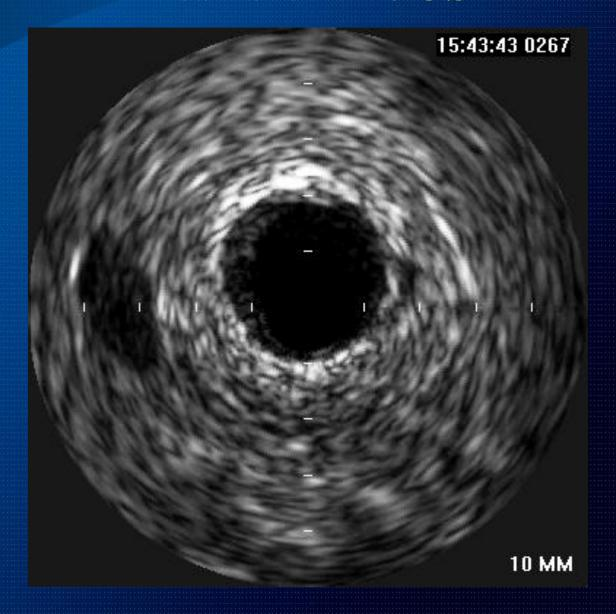



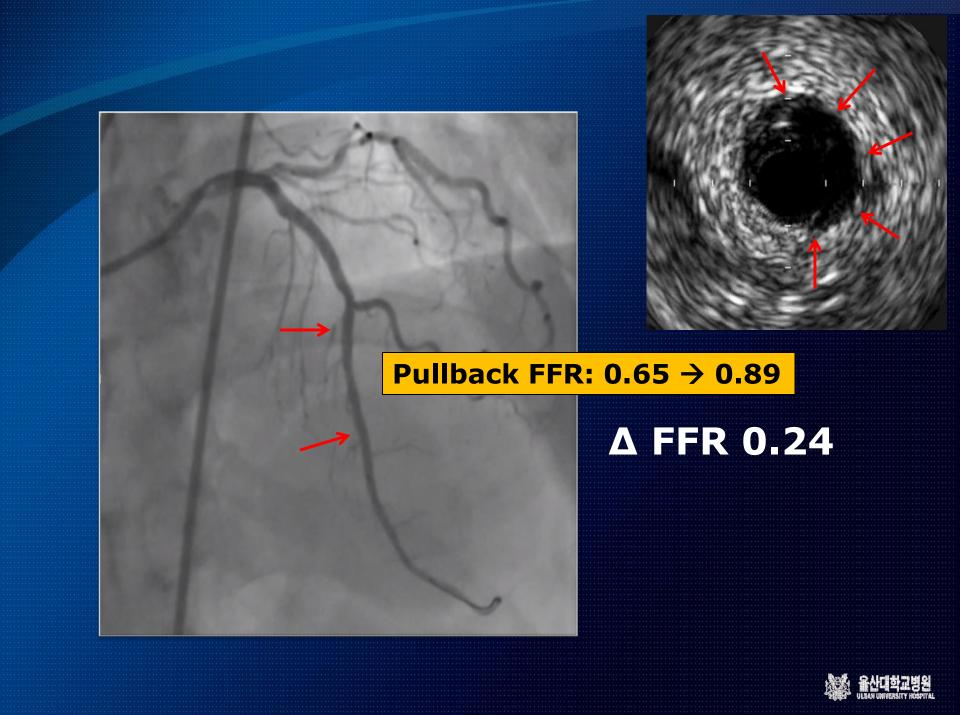

# Additional Stenting at LAD

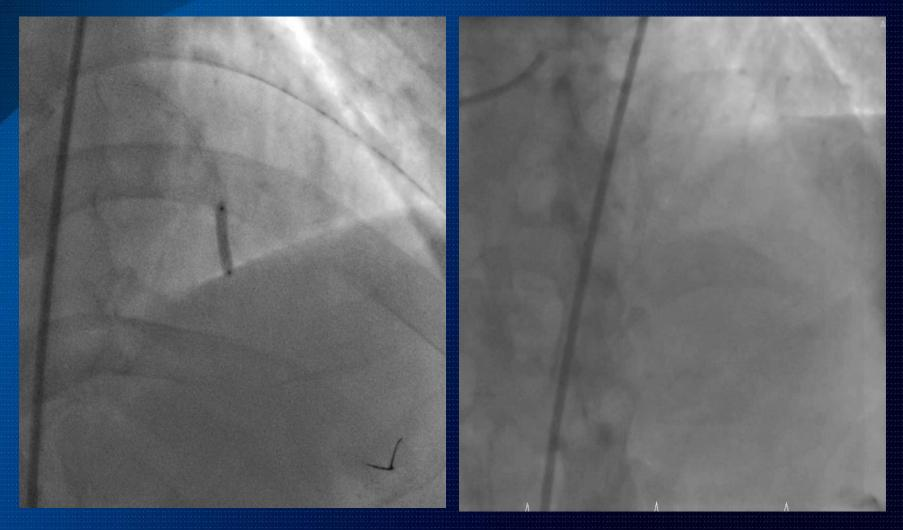

DES 2.75 x 14 mm



### FFR after additional stenting

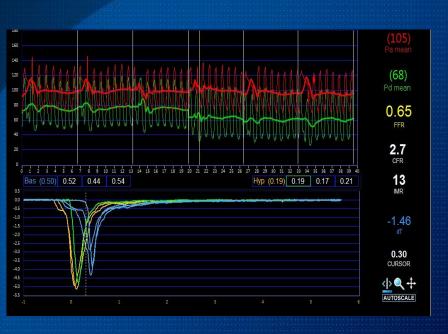



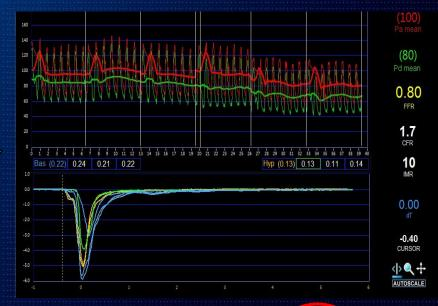

FFR: 0.80→ 0.65

FFR: 0.90→ 0.80



### Take Home Messages

- The angiogram is frequently misleading and QCA is no longer the gold standard for lesion severity, especially in intermediate lesions.
- FFR is presently the optimal method to decide if intervention is needed in intermediate lesions and in complicated lesions even though it can not explain the reason of the complication
- IVUS contributes greatly to achieving technically an optimal PCI and can show PCI complications



# Thank you for your attention!



